

## Indian Journal of Physiology and **Pharmacology**



Case Report

# Capecitabine-induced lupus erythematosus: A rare occurrence

Nimarbir Kaur Dhanju<sup>1</sup>, Sharang Gupta<sup>1</sup>, Rishu Sarangal<sup>1</sup>, Dimple Chopra<sup>1</sup>

<sup>1</sup>Department of Dermatology, Government Medical College, Patiala, Punjab, India.

#### \*Corresponding author:

Rishu Sarangal, Department of Dermatology, Government Medical College, Patiala, Punjab, India.

sarangalr@gmail.com

Received: 12 January 2024 Accepted: 07 August 2024 EPub Ahead of Print: 11 January 2025 Published: 31 March 2025

10.25259/IJPP\_13\_2024

#### **Quick Response Code:**



#### **ABSTRACT**

Drug-induced lupus erythematosus (LE) is an autoimmune event where the patient develops cutaneous LE-like symptoms after exposure to certain drugs. Capecitabine is an antineoplastic drug that is used in the treatment of various cancers. Here, we report a case of a 36-year-old female, a known case of stage-4 metastatic breast carcinoma, who presented with photosensitive erythematous plaques on the face, neck and forearms along with thrombocytopenia after the fourth cycle of capecitabine. Clinical presentation and dermoscopy of the rash were consistent with subacute cutaneous lupus erythematosus (SCLE), which was confirmed by skin biopsy and serology. Skin lesions, as well as thrombocytopenia, improved after stopping capecitabine. This is the first case report of SCLE induced by capecitabine from our country.

Keywords: Capecitabine, Chemotherapy, Drug-induced subacute lupus erythematosus

#### INTRODUCTION

Lupus erythematosus (LE) is a diverse group of autoimmune connective tissue disorders characterised by the existence of autoantibodies against nuclear and cytoplasmic antigens.<sup>[1]</sup> Drug-induced erythematosus (DILE) forms 6-12% of all lupus cases, which is an autoimmune phenomenon where patients develop LE-like features after exposure to certain drugs. More than 100 drugs have been associated with DILE, such as procainamide, hydralazine, interferon alpha, isoniazid, minocycline, phenytoin, penicillamine, carbamazepine and ethosuximide, and the list is increasing with the advancement of newer biologic agents.<sup>[2]</sup>

Capecitabine is an orally administered antimetabolite chemotherapeutic drug used for various cancers, including metastatic breast and bowel cancer.[3] The most common side effects include low white blood cell (WBC) count, anaemia, hand-foot syndrome, diarrhoea, elevated liver enzymes, skin rashes, itching and abdominal pain. [4] There are few case reports on the association of DILE with capecitabine in the current literature and none from our country.[5-11] We report a case of drug-induced subacute cutaneous lupus erythematosus (SCLE) in a patient receiving capecitabine for metastatic breast carcinoma.

#### **CASE REPORT**

A 36-year-old female, who was under treatment in radiation oncology for metastatic breast carcinoma for 2 years, presented to our outpatient department with photosensitive skin rash from

This is an open-access article distributed under the terms of the Creative Commons Attribution-Non Commercial-Share Alike 4.0 License, which allows others to remix, transform, and build upon the work non-commercially, as long as the author is credited and the new creations are licensed under the identical terms. ©2025 Published by Scientific Scholar on behalf of Indian Journal of Physiology and Pharmacology

1 week. Her oncology record showed that she was diagnosed with a case of breast carcinoma in 2020, for which a modified radical mastectomy with axillary lymphadenectomy was done, and she was started on tamoxifen. However, after 2 years, her contrast-enhanced computerised tomography pelvis showed signs of osseous metastasis, and whole abdomen ultrasonography showed hepatic metastasis as well. The patient was then started on palliative treatment with oral capecitabine as monotherapy 1250 mg/m<sup>2</sup> twice daily for 2 weeks, followed by a 1-week rest period in 3 3-week cycles and anastrozole 1 mg once daily.

After completing 4th cycle of chemotherapy, she developed a skin rash and thrombocytopenia. The skin lesions were multiple, polycyclic, erythematous, mildly scaly plaques distributed on photoexposed areas, including the face, neck and extensors of forearms [Figure 1a and b]. A single blister on the erythematous plaque was seen on the left arm [Figure 1c]. She had no other features of LE. On dermoscopy, patchy white scales on a pink-red background and red structureless areas suggestive of SCLE were seen [Figure 2a]. Histopathology showed thinning of the epidermis exhibiting spongiosis along with basal layer vacuolation. Dermis showed collagenisation with pigment incontinence and focal lymphocyte inflammatory infiltrate [Figure 2b and c], confirming the diagnosis of LE. The autoimmune profile workup revealed a positive antinuclear antibody (ANA) titre of >1:100. Her blood counts were haemoglobin - 7.9 g, WBC - 5210 and platelet count - 62000 (thrombocytopenia). We could not perform anti-histone antibody testing due to non-availability in our hospital. However, there was a clear temporal relationship between the appearance of photosensitive SCLE and thrombocytopenia with capecitabine.

Her capecitabine cycles were withheld, and she was started with hydroxychloroquine 200 mg twice a day along with topical corticosteroid and sun protection. Her lesions rapidly improved with the treatment in a week.

#### **DISCUSSION**

To diagnose and classify DILE, the following guidelines are

- Treatment with suspected drug for at least 1 month or longer
- Symptoms/organ involvement: myalgia, fever, serositis, arthralgia and dermatological rash
- 3. Laboratory findings: ANA titre, anti-histone antibodies positive with other anti-Sm and anti-double-stranded DNA being negative
- Improvement in symptoms within days to a week with discontinuation of the drug.

DILE can present as systemic LE, SCLE, chronic cutaneous LE and cutaneous LE tumidus. Drug-induced SCLE is the most common variant, and its clinical features include annularpolycyclic lesions.<sup>[2]</sup> It may present weeks to months after initiation of the offending drug.<sup>[2,5]</sup> According to a PubMed search, there are only 16 case reports of DILE after capecitabine to date. Out of which, SCLE was seen in 11 patients.<sup>[5-7]</sup> Systemic lupus erythematosus was seen in 2 cases<sup>[5,8]</sup> and discoid lupus erythematosus was seen in 3 cases. [5,9,10] Most of the cutaneous lesions occurred after 2 cycles of capecitabine. [5] Capecitabine is an antineoplastic drug that is enzymatically converted to 5- fluorouracil (5-FU), which is a pyrimidine analogue and interferes with tumour cell proliferation by inhibiting DNA synthesis. It is taken orally and is used in the treatment of metastatic breast cancer and colorectal cancer.[11] Previous animal studies have demonstrated a link between 5-FU, ultraviolet B (UVB) radiation and the development of cutaneous lupus-like lesions, as 5-FU damages the basal layer of the epidermis and makes the epidermis more susceptible to UVB damage.[12] Studies have also hypothesised that chemotherapeutic agents translocate SSA/Ro to the surface of basal keratinocytes in a manner similar to UVB light.[13,14] These hypotheses can explain the pathogenesis of photosensitive drug-induced SCLE secondary to capecitabine.

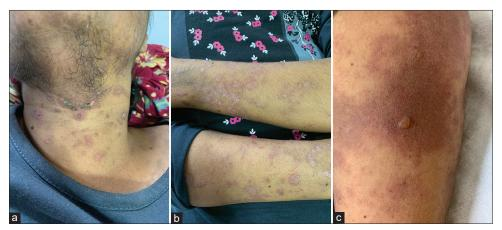

Figure 1: (a-b) Multiple, polycyclic, erythematous, mildly scaly, plaques distributed on photoexposed areas. (c) Single blister on erythematous plaque was seen on the left arm.

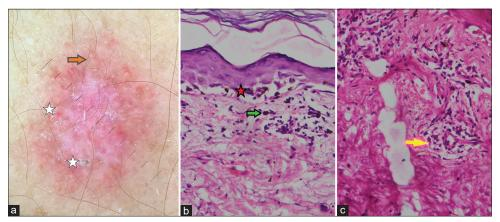

Figure 2: (a) Dermoscopic examination revealing patchy white scales (white star) on pink red background and red structureless areas (red arrow) (Heine Delta 20T dermatoscope, non-polarized contact mode, ×0). (b) Basal layer vacuolation (red star) and pigment incontinence (green arrow), (c) Lymphocytic infiltrate (yellow arrow) in the dermis (H&E stain, ×40). H&E: Haematoxylin and Eosin.

### **CONCLUSION**

Till date, only a few cases of drug-induced LE have been reported and none has been reported from India. Considering the increasing use of capecitabine in cancer therapy, an understanding of this under-reported cutaneous manifestation is of utmost importance in this exposed legion of patients.

Ethical approval: Institutional Review Board approval is not required.

**Declaration of patient consent:** The authors certify that they have obtained all appropriate patient consent.

Financial support and sponsorship: Nil.

**Conflicts of interest:** There are no conflicts of interest.

Use of artificial intelligence (AI)-assisted technology for manuscript preparation: The authors confirm that there was no use of artificial intelligence (AI)-assisted technology for assisting in the writing or editing of the manuscript and no images were manipulated using AI.

#### **REFERENCES**

- Sarzi-Puttini P, Atzeni F, Capsoni F, Lubrano E, Doria A. Druginduced lupus erythematosus. Autoimmunity 2005;38:507-18.
- Solhjoo M, Goyal A, Chauhan K. Drug-induced lupus erythematosus. In: StatPearls. Treasure Island, FL: StatPearls Publishing; 2022.
- Marshall JL, Hwang JJ. Capecitabine: Fulfilling the promise of oral chemotherapy. Expert Opin Pharmacother 2002;3:733-43.
- Shah RA, Bennett DD, Burkard ME. Photosensitive lichenoid skin reaction to capecitabine. BMC Cancer 2017;17:866.
- Shakhbazova A, Marsch AF. Systemic 5-fluorouracil induced lupus erythematosus: A review of the literature. Dermatol Online J 2019;25:13030/qt3nw0p7hn.
- Rocha A, de Almeida HL Jr., Zerwes G, de Oliveira

- Filho UL. Capecitabine-induced subacute cutaneous lupus erythematosus. An Bras Dermatol 2019;94:618-9.
- Montero-Menárguez J, Gutiérrez-Collar C, Puerta-Peña M, Mitsunaga K, Peralto JL, Velasco-Tamariz V. Subacute cutaneous lupus erythematosus induced by Capecitabine: Confocal microscopy and dermoscopy findings. Dermatol Ther 2022;35:e15705.
- Kharmoum S, Soughi M. Toxidermy mimicking acute chemotherapy-induced lupus erythematosus. Pan Afr Med J 2018;29:66.
- Cohen PR. Discoid lupus erythematosus lesions associated with systemic fluorouracil agents: A case report and review. Cureus 2020;12:e7828.
- 10. Heo JH, Hyun HN, Lee SB, Yoon HS, Lee SH, Yeom SD, et al. A case of capecitabine-induced discoid lupus erythematosus. Ann Dermatol 2020;32:348-50.
- 11. Wagstaff AJ, Ibbotson T, Goa KL. Spotlight on capecitabine in the management of advanced breast cancer. Am J Cancer 2003;2:137-40.
- 12. Yoshimasu T, Nishide T, Seo N, Hiroi A, Ohtani T, Uede K, et al. Susceptibility of T cell receptor-alpha chain knock-out mice to ultraviolet B light and fluorouracil: A novel model for drug-induced cutaneous lupus erythematosus. Clin Exp Immunol 2004;136:245-54.
- 13. Furukawa F. Antinuclear antibody-keratinocyte interactions in photosensitive cutaneous lupus erythematosus. Histol Histopathol 1999;14:627-34.
- 14. Adachi A, Nagai H, Horikawa T. Anti-SSA/Ro antibody as a risk factor for fluorouracil-induced drug eruptions showing acral erythema and discoid-lupus-erythematosus-like lesions. Dermatology 2007;214:85-8.

How to cite this article: Dhanju NK, Gupta S, Sarangal R, Chopra D. Capecitabine-induced lupus erythematosus: A rare occurrence. Indian J Physiol Pharmacol. 2025;69:96-8. doi: 10.25259/IJPP\_13\_2024